Supplementary material 1. Electrocardiogram (leads V1-V2) of patients with Brugada phenocopy.



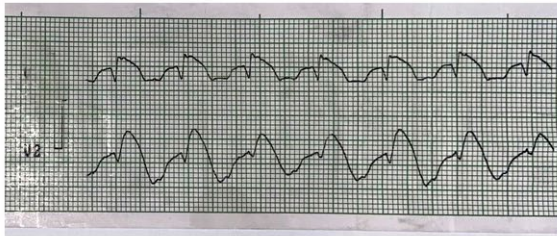

Case 1: Hyperkalemia



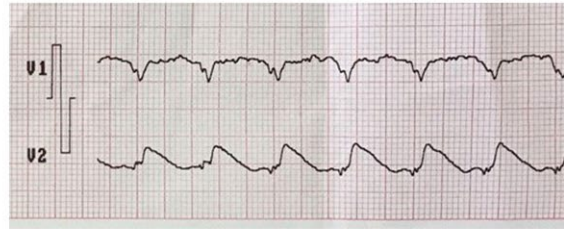

Case 2: STEMI and cardiogenic shock



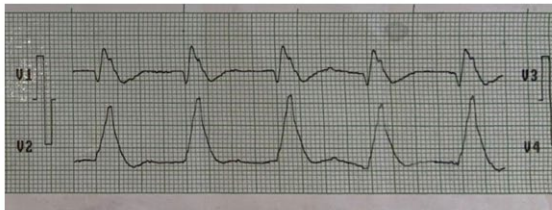

Case 3: Pulmonary embolism



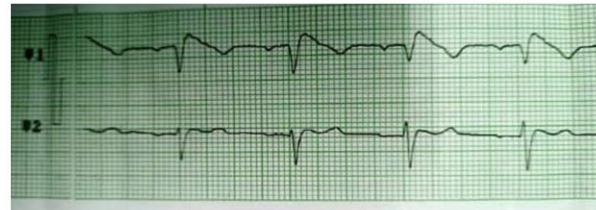

Case 2: STEMI



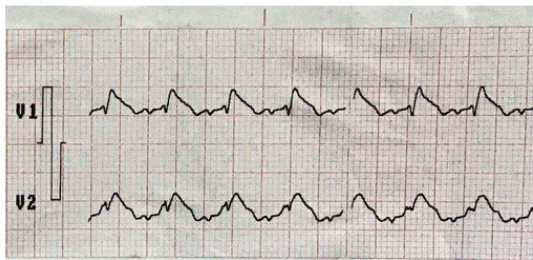

Case 5: COVID-19 and septic shock



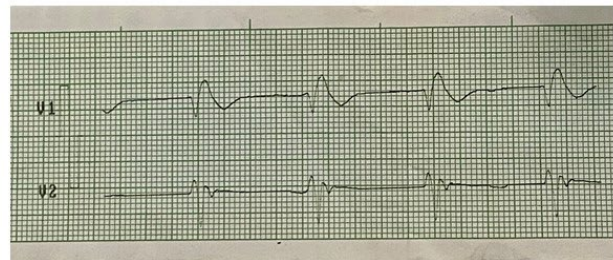

Case 6: COVID-19

Case 7: NSTEMI

